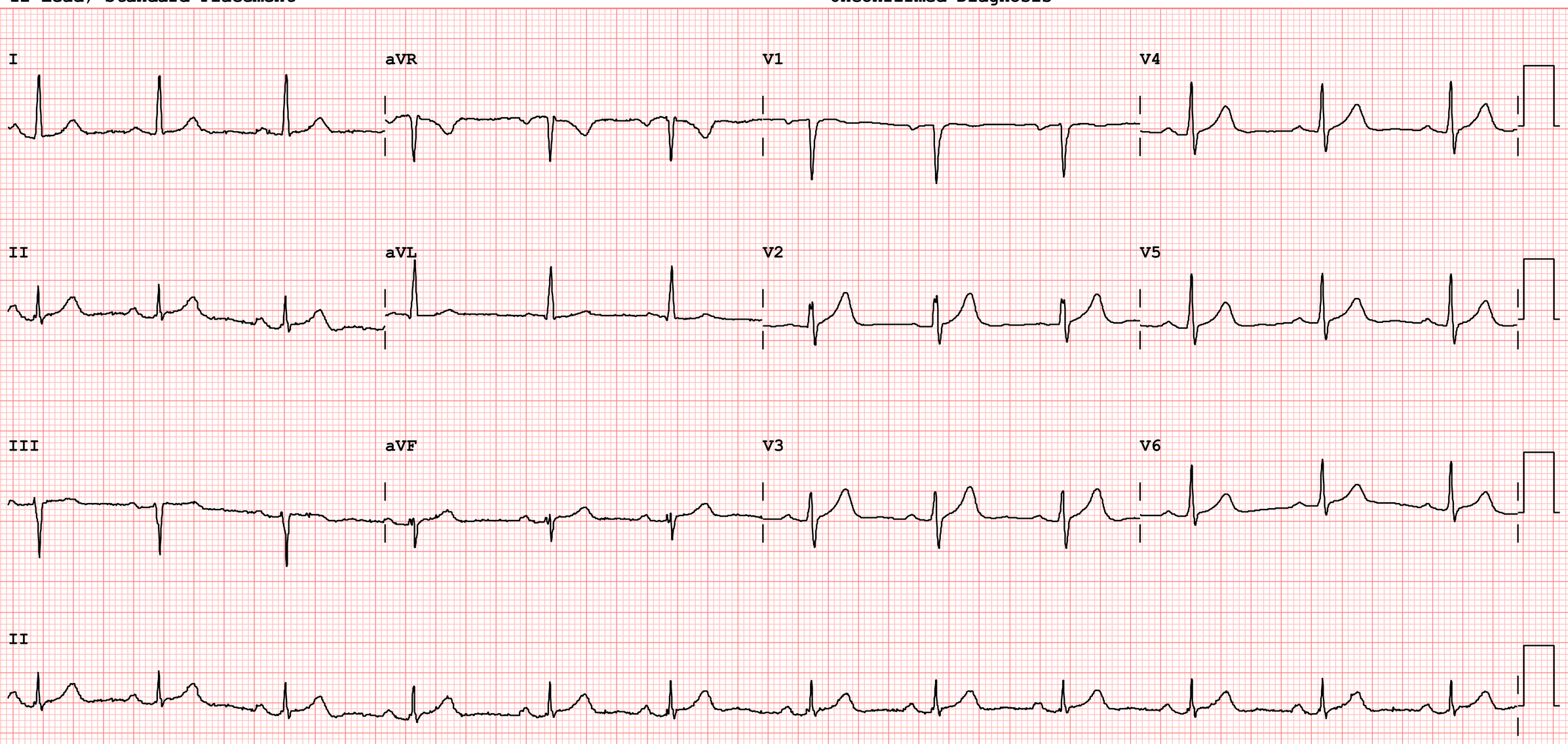
YAMSANI NARASIMHAMURTHY 06/08/2022 11:09:32

66 Years Male SRINIVASA HEART CENTRE,HNK,WGL.

Rate	70	. SINUS RHYTHM	normal P axis, V-rate 50- 99
RR	857	. ABNORMAL R-WAVE PROGRESSION, EARLY TRANSITION	QRS area>0 in V2
PR	171	. ST ELEVATION, CONSIDER INFERIOR INJURY	ST >0.08mV, II III aVF
QRSD	88	. BASELINE WANDER IN LEAD(S) V6	
QT	354		
QTcB	382		
QTcF	373		
--AXIS--			
P	44		
QRS	-7		
T	46		

- ABNORMAL ECG -

12 Lead; Standard Placement Unconfirmed Diagnosis



Device: Speed: 25 mm/sec Limb: 10 mm/mV Chest: 10.0 mm/mV F 60~ 0.15-150 Hz 100B CL P?